

Crushing Trauma and Its Aftermath

Crush Injury
Crush Syndrome
Compartment Syndrome



**EMERGENCY MEDICAL
SERVICES AGENCY**
LOS ANGELES COUNTY

Crushing Mechanisms



Building & structure collapse



Earthquakes



Explosions



Motor vehicle accidents



Entrapment



Direct impact



Lack of spontaneous movement






Deep sleep



Coma

Crushing Force



- External crushing force applied to body
 - ◆ High pressure short duration
 *leg(s) slammed between two bumpers*
 - ◆ Low pressure long duration
 *partially buried in collapse or cave in*
 - ◆ High pressure long duration
 *generally results in amputation or death*

Involved Anatomy



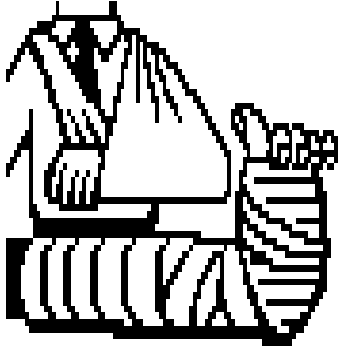

- Upper extremities & pectoral girdle
- Lower extremities & pelvic girdle
- Other body areas generally result in immediate death



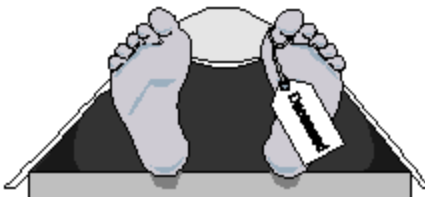

- Head
- Abdomen
- Chest

Crush Injury

Cellular Response



- Damage results in loss of cell membrane integrity
 - ◆ Intracellular contents spill into surrounding tissues and spaces
 - ◆ Histamine causes vasodilation & increased capillary permeability
- Continued pressure impairs circulation
 - ◆ Local tissue hypoxia
 - ▢ Anaerobic metabolism
 - ◆ Build up of cellular toxins in injured tissues
 - ▢ Lactic acid, uric acid, Potassium, Phosphates, Myoglobin

Crush Syndrome

Vascular Response

- Crushing pressure sustained
 - ◆ Body adapts to decreased vascular space
- Crushing pressures released
 - ◆ Blood flows into tissues (re-perfusion)
 - 📄 redistributive hypovolemia
 - 📄 wounds in crushed limb may begin to bleed
- Chemicals & toxins enter systemic circulation

Crush Syndrome

Systemic Response

- Cardiovascular shock
 - ◆ Third spacing - fluids leave damaged vascular space
- Blood chemistry is altered
 - ◆ Decreased pH (increased acidity)
 - 📄 Increase of Lactic acid, Uric acid
 - ◆ Hyperkalemia (increased K^+)
 - ◆ Hyperphosphatemia
 - ◆ Hypocalcemia
 - ◆ Increased myoglobin in blood



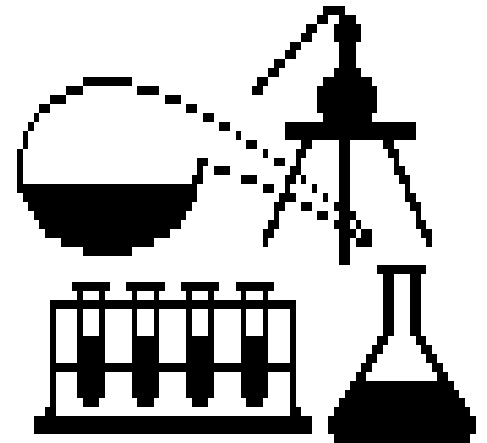

Crush Syndrome

Cardiac Response

- Hyperkalemia

- ◆ ECG changes

- 📄 peaked T waves
- 📄 widened QRS complex
- 📄 disappearing/absent P wave

- ◆ Cardiac dysrhythmias

- 📄 heart blocks
- 📄 V-tach
- 📄 V-fib
- 📄 asystole



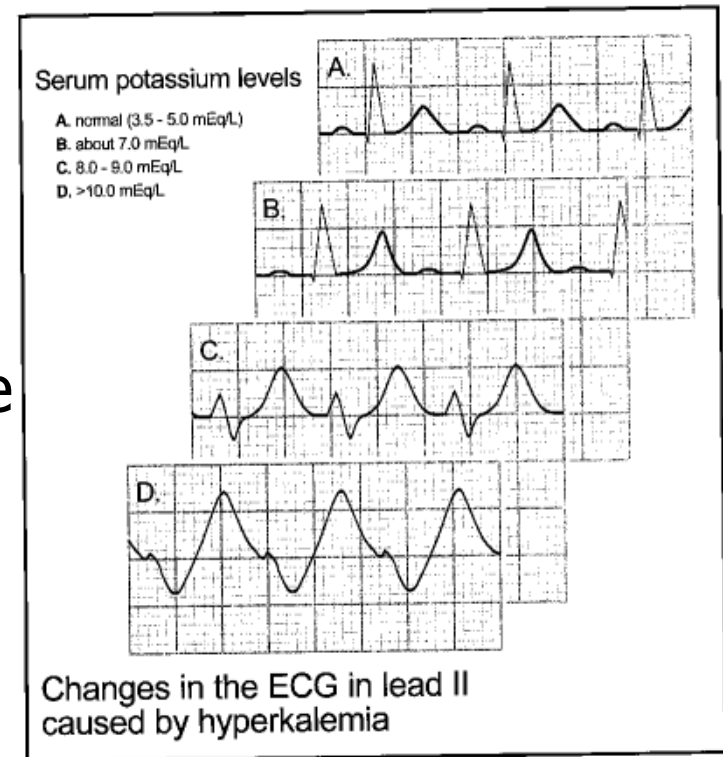

Crush Syndrome

Renal Response

- Myoglobin

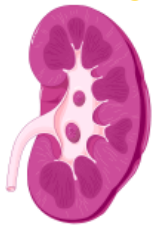

- ♦ Small amounts normally filtered out through kidneys

- ♦ Acidic environment causes myoglobin to precipitate out in kidney tubules

📄 Urine becomes reddish-brown, cola colored

- ♦ Causes kidney failure



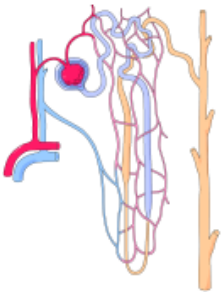

Crush Injury/Syndrome Management



- “Treatment in the rubble”
 - ◆ Treatment should be started before pressure is released
 - ◆ Treatment may be hampered by the multi-causality incident and confined space of crush injury situations
 - ◆ Attempt to coordinate release of pressures with extrication specialists

Crush Injury/Syndrome


Basic Treatment



- Manage airway - assume dust inhalation
 - ◆ Wipe out mouth with damp cloth
 - ◆ Administer O₂ via mask or provide dust filter mask
 - ◆ Albuterol by hand-held nebulizer for wheezing
- Start IV in unaffected limb
- Hydrate both adult and pediatric patients with 20ml/kg of NS

Crush Injury/Syndrome

Psychological Support



- Panic & agitation is common place
 - 📄 "Don't leave me in here"
 - 📄 "Get me out NOW!"
- ◆ Talk to patient
 - 📄 Patient may get ignored during technical aspects of rescue
 - 📄 Don't comment on future use or loss of limb
 - 📄 Field amputation by qualified MD may be necessary

Crush Syndrome Management

- Indications for treatment
 - ◆ Suspicion of hyperkalemia - ECG changes
 - ◆ Patient trapped longer than four hours
- Prehospital management
 - ◆ Albuterol 2.5mg/3ml NS continuous inhalation
 - ◆ Calcium chloride 1 gram IVP
 - ◆ Sodium bicarbonate IV Infusion
 - 📄 Add 1mEq/kg to first liter of NS after calcium chloride administration

Assessment of Crush Victims - Post Rescue



- Marks on victim may be minimal
 - ◆ Keep limb(s) at heart level
 - ◆ Use non-compressive splints
- Paralysis/weakness of affected limbs
 - ◆ Mimics spinal cord injury
- Hypotension and tachycardia
 - ◆ Redistributive hypovolemia
- Tachypnea
 - ◆ Metabolic acidosis

Assessment of Crush Victims - Post Rescue



- Pain or paresthesia may increase
 - ◆ Consider Morphine 2 - 20mg IVP or 10mg IM
 - 📄 Pediatrics 0.1mg/kg IVP or IM
- Distal pulses may be absent
- Progressive swelling of affected area
 - ◆ Compartment syndrome

Compartment Syndrome



- Usually happens to large muscle groups such as quadriceps & gluteal muscles

Compartment Syndrome


Pathophysiology



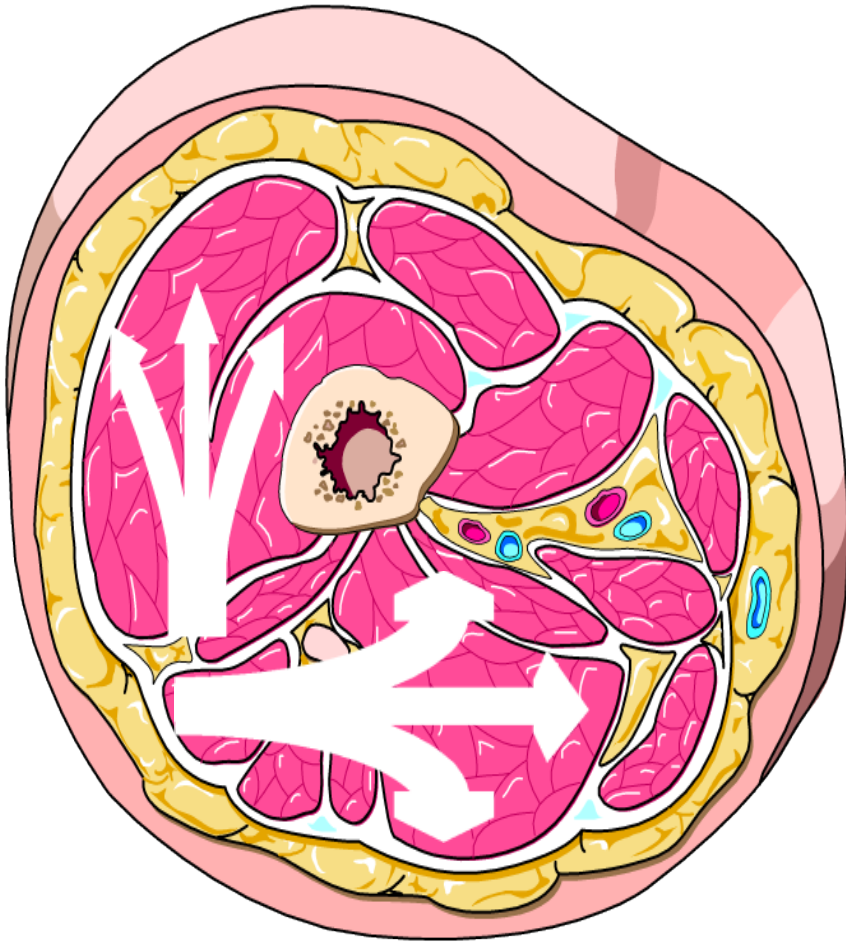

- Fluids re-perfuse damaged areas
 - Muscle tissues become swollen inside fibrous sheaths
 - Increased swelling results in increased pressure

Compartment Syndrome

Signs and Symptoms



- General findings
 - ◆ Pallor
 - ◆ Paralysis
 - ◆ Pulselessness
 - ◆ Pain on passive stretch
 - ◆ Paresthesia
- Most significant findings
 - ◆ Pain on passive stretch
 - ◆ Sensory impairment

Compartment Syndrome

Treatment



- Early recognition of developing emergency decreases disability
- Not treated in the field
 - Requires a fasciotomy to open the muscle compartment

Predictable Injuries and Complications



- ♦ Direct major organ injury
- ♦ Lacerations
- ♦ Fractures
- ♦ Dust inhalation
- ♦ Crush injury
- ♦ Crush syndrome
- ♦ Compartment syndrome